CLINICAL EXAMINATION Ear

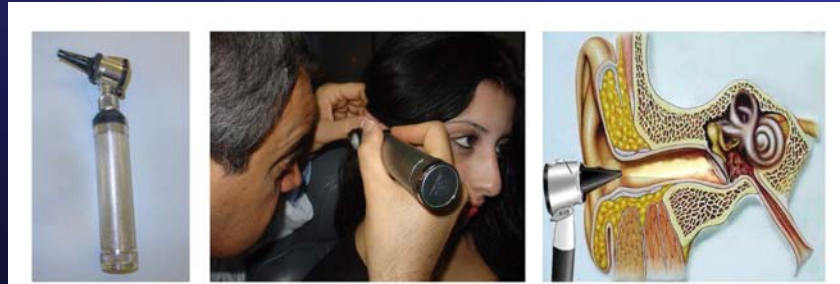

Fatthi Abdel Baki MD

Instruments



Ear Speculum



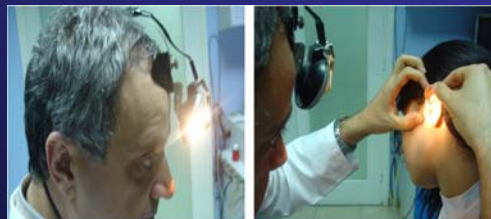

Head Light

Clinical examination

Ear Endoscope

Clinical examination



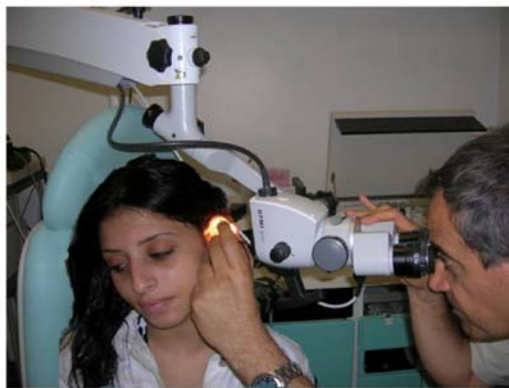

Otomicroscope



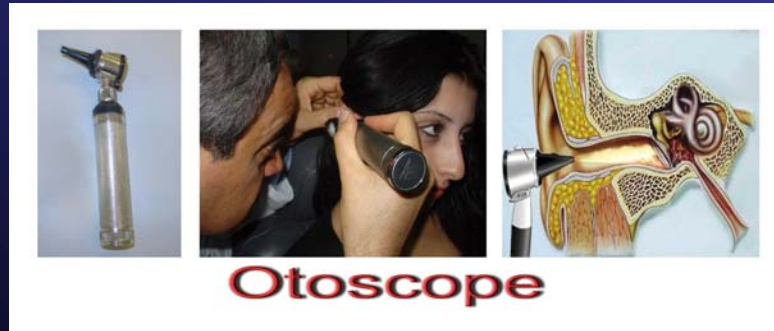

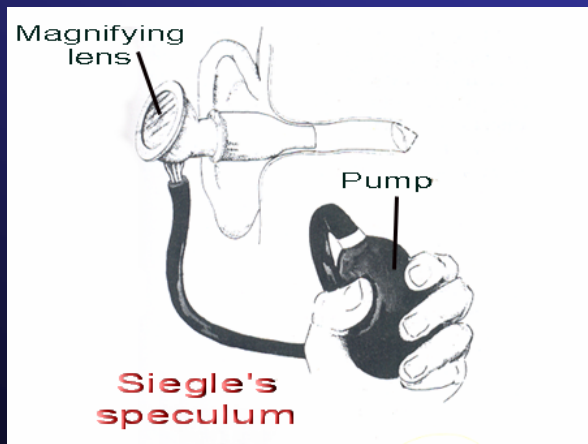

Clinical examination



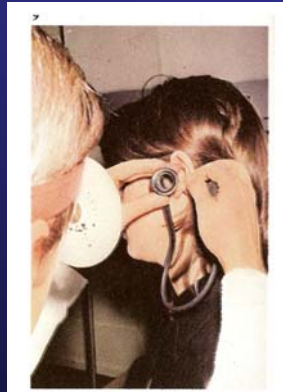

Siegle
Speculum

Clinical examination



Pneumatic Otoscope

Otoscopy



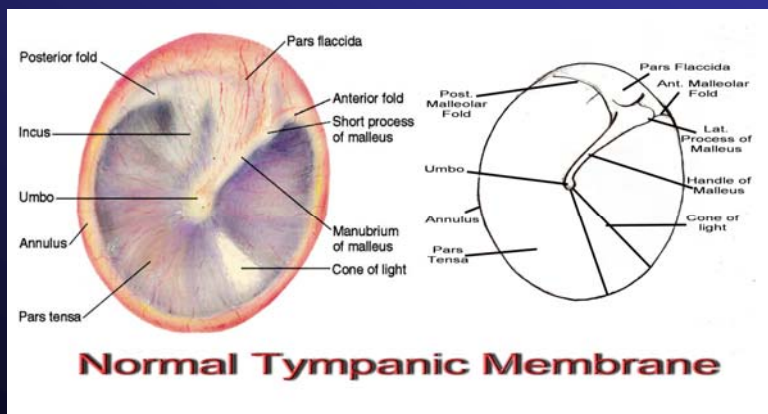

Otoscopy Value

External Ear:

All lesions can be seen by otoscopy



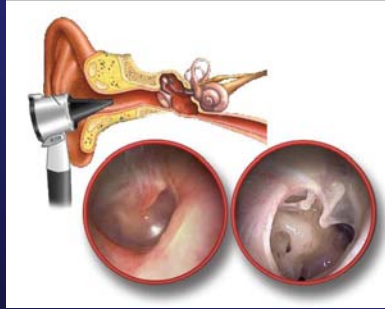

Inner Ear and IAC:

All lesions can not be seen



Middle Ear:

Some pathology can be seen either through a translucent TM or through a TM perforation



Cranial Nerve Examination

Cranial Nerve Examination

5th & 6th



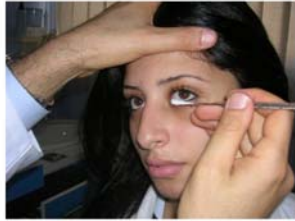

Corneal reflex
(5th CN)



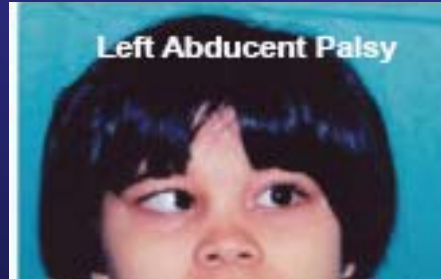

Left Abducent Palsy

Cranial Nerve Examination

7th



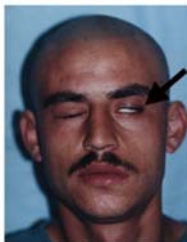

Orbicularis
Occuli
Paralysis



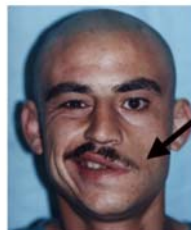

Orbicularis
Oris Paralysis



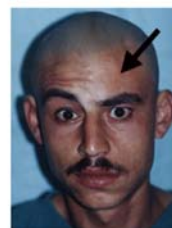

Frontalis
Paralysis

Cranial Nerve Examination 8th



Tuning Forks



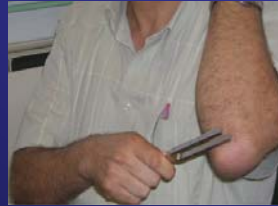

Cranial Nerve Examination 8th



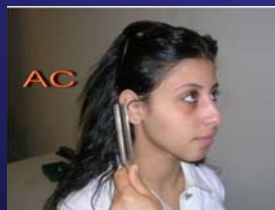

Rinne's Test



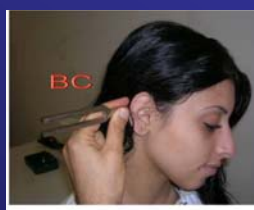

Rinne's Test



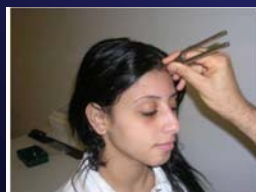

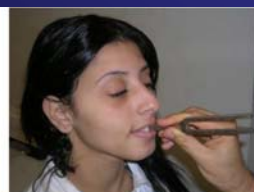

Weber's Test

Cranial Nerve Examination

Lower 4 cranial nerves



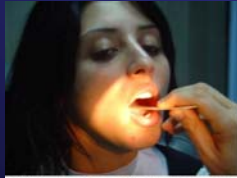

9th Cranial nerve



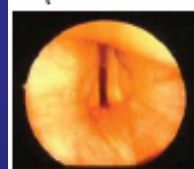

10th cranial n.



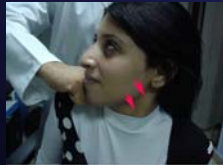

11th Cranial nerve



12th Cranial nerve

END